

CASE REPORT

Etsuko Fukaya · Hiroshi Watanabe · Hiroko Kobayashi
Takashi Yokota · Osamu Yamaguchi · Reiji Kasukawa
Yukio Sato

A case of interstitial cystitis accompanying Sjögren's syndrome

Received: May 29, 2004 / Accepted: November 4, 2004

Abstract A 51-year-old woman with interstitial cystitis was referred for screening of autoimmune disease. She was positive for results of Schirmer and Saxon tests and for ss/A and ss/B antibodies. Autoantibodies to type 3 muscarinic acetylcholine receptor were detected in the patient's serum by Western blotting. We diagnosed her as having interstitial cystitis accompanying Sjögren's syndrome. To enable early treatment, interstitial cystitis should be considered when patients with Sjögren's syndrome complain of urinary symptoms.

Key words Anti type 3 muscarinic acetylcholine receptor antibody · Interstitial cystitis · Sjögren's syndrome

Introduction

Interstitial cystitis is a chronic inflammatory urologic condition mainly affecting women. The most widely accepted theories regarding the etiology of interstitial cystitis are (1) increased permeability of the bladder epithelium due to a deficient glycosaminoglycan layer allowing an unspecific toxic substance to cause inflammation¹ and (2) production of inflammation mediators as a result of activation of mast cells.^{2–4} However, the etiology and pathogenesis of interstitial cystitis remain unclear. Although the cause of this disease has not been fully elucidated, it is known to accompany thyroid disease, systemic lupus erythematosus,^{5,6} Sjögren's syndrome,⁷ ulcerative colitis, and Crohn's disease.⁸ Since

infiltration of Th2 lymphocytes, eosinophils and mast cells is seen in the mucous membrane of the urinary bladder,⁹ autoimmune mechanisms are believed to be at work.

Sjögren's syndrome is an autoimmune disease characterized by lymphocyte infiltration of the exocrine glands, particularly, the lacrimal and salivary glands. Recent studies suggest that autoantibody to type 3 muscarinic acetylcholine receptor (M3R) may contribute to sicca symptoms and may explain associated features of autonomic dysfunction in some patients.¹⁰

Interstitial cystitis accompanying Sjögren's syndrome was first reported by Van De Merwe and colleagues in 1993.⁷ To the best of our knowledge, only three reports on interstitial cystitis accompanying Sjögren's syndrome have been published in Japan over the last 10 years.^{11–13} In this report, we present a case of interstitial cystitis accompanying Sjögren's syndrome.

Case report

A 51-year-old woman with interstitial cystitis was referred to our department by the urology department of our institution in December 1998 to undergo screening for autoimmune disease. In 1983, the patient had been diagnosed with rheumatoid arthritis by another physician and was treated with unknown medication until 1988, when she stopped consulting the physician. From July 1998, the patient experienced dryness of the eyes and mouth, and in December of the same year, she consulted the urology department for examination of increased urinary frequency.

Urinalysis conducted in the urology department showed sterile hematuria, with 15–20 red cells and 1–3 white cells per high-power field. An intravenous urographic examination showed bilateral ureteral dilatation and hydronephrosis (Fig. 1). A cystogram showed an irregular bladder of small volume, only 70 ml (Fig. 2). Cystoscopy demonstrated redness, swelling, extensive ecchymosis, and petechial hemorrhage of the mucosal surface, and urothelial biopsy revealed infiltration of lymphocytes, plasmacytes, and mast

E. Fukaya · H. Watanabe (✉) · H. Kobayashi · Y. Sato
Department of Internal Medicine II, Fukushima Medical University,
1 Hikarigaoka, Fukushima 960-1295, Japan
Tel. +81-24-547-1111; Fax +81-24-547-2055
e-mail: chiehiro@fmu.ac.jp

T. Yokota · O. Yamaguchi
Department of Urology, School of Medicine, Fukushima Medical
University, Fukushima, Japan

R. Kasukawa
Institute of Rheumatic Disease, Ohta General Hospital Foundation,
Koriyama, Japan



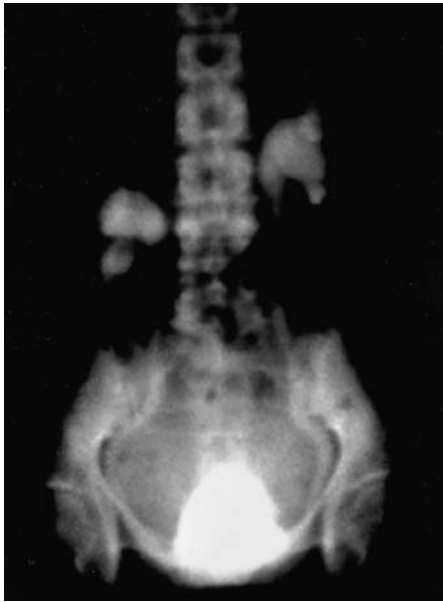

Fig. 1. Intravenous urographic examination revealed dilatation of the urinary tract and renal pelvis



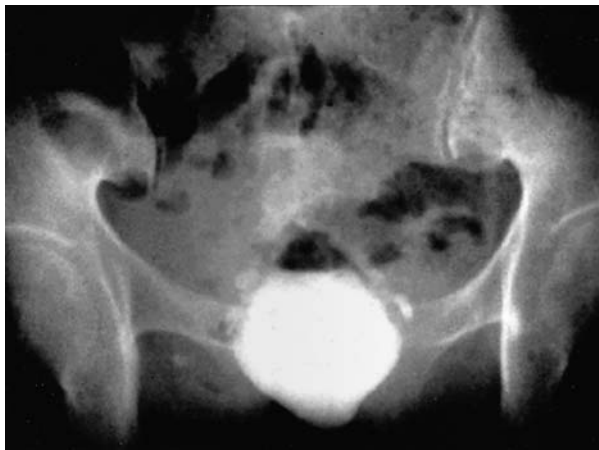

Fig. 2. Cystography confirmed poor bladder filling, and bladder volume was 70ml

cells accompanying submucosal edema (Fig. 3). Based on the above findings, the patient was diagnosed as having interstitial cystitis according to the diagnostic criteria established by the National Institutes of Health.¹⁴ In addition, laboratory testing showed a positive reaction to antinuclear antibody, and the patient was consequently referred to our department to undergo screening for autoimmune disease.

On admission, mild pallor of the palpebral conjunctiva and bilateral deformation of the proximal and distal joints of the thumb were evident. The oral mucosa and tongue were dry. No other abnormality was seen.

Laboratory data at admission were as follows. Urinalysis: occult blood (+). Complete blood count: white blood

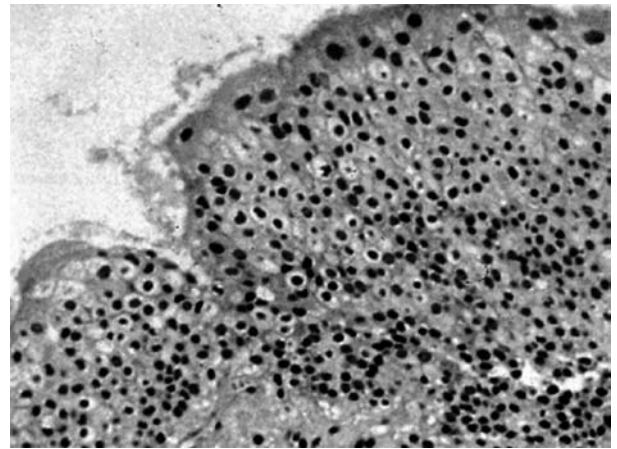

Fig. 3. Biopsy specimens of urinary bladder showed diffuse subepithelial edema and multiple foci of inflammatory infiltrates with lymphocytes, plasmacytes, and mastocytes (H&E stain)

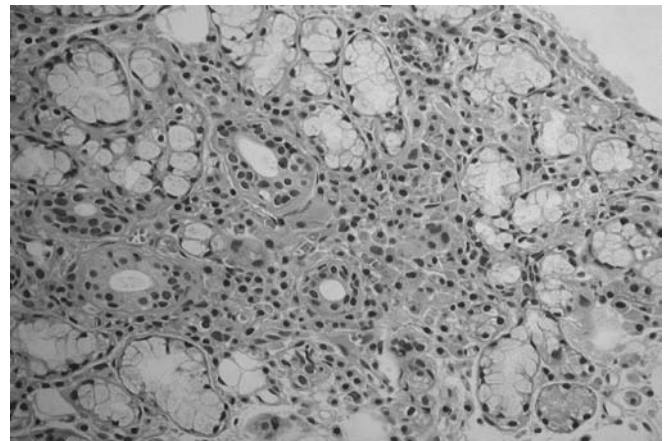

Fig. 4. Biopsy of labial salivary gland shows periductal infiltration of lymphocytes and plasmacytes (H&E stain)

cell count, 3000/ μ l; red blood cell count, 2810000/ μ l; Hb, 9.6g/dl; platelet count, 209000/ μ l; erythrocyte sedimentation rate, 188mm (60 min). Serum biochemistry: blood urea nitrogen, 8mg/dl; creatinine, 0.7mg/dl; IgG, 2180mg/dl; IgM, 158mg/dl; C3, 34mg/dl; C4, 13mg/dl; CH₅₀, 24.2U/ml; IC-C1q, 9.9 μ g/ml; IC-C3d, 26.6 μ g/ml. Immunological tests: antinuclear antibody, 1280 \times (Ho, Sp); anti-DNA antibody, 8.3IU/ml; anti-Sm antibody, 0.2IU/ml; anti ss-A antibody, 157IU/ml; anti ss-B antibody, 60.3IU/ml; rheumatoid factor, 699IU/ml. Ophthalmological examination: corneal erosion and positive results of Schirmer test (right: 2mm; left: 2mm). Saxon test: reduced salivary secretion (0.6g/2min). Biopsy of labial salivary gland: periductal infiltration of lymphocytes (Fig. 4).

Furthermore, blot reactivity to human M3R in the patient's serum was checked by Western blotting. We observed blot reactivity to M3R in patient's serum;

however, no blot reactivity was observed in serum of a healthy control (Fig. 5).

Based on the above findings and the history of dry eyes and mouth, the patient was diagnosed as having Sjögren's syndrome according to the European Sjögren's syndrome diagnosis criteria.¹⁵ Because interstitial cystitis was thought to be a complication of Sjögren's syndrome, administration of prednisolone was initiated at 30 mg/day. In response to this, urinary volume increased but urinary frequency did not improve. Hydraulic dilatation was additionally performed, and urinary frequency improved.

Discussion

Interstitial cystitis is a cryptogenic chronic inflammatory urologic condition. The incidence of this condition in Japan is 4.5 cases per 100 000 women,¹⁶ a lower frequency than those reported in other countries: 52–67 cases per 100 000 women in America;¹⁷ 18.1 per 100 000 or 10.6 per 100 000 women in Finland;¹⁸ and 8–16 per 100 000 women in the Netherlands.¹⁹ This geographical variation in incidence might be due to racial factors or to diagnostic criteria. Furthermore, clinical symptoms and pathological findings are nonspecific, and diagnosis is based on various factors such as sterile urine and cystoscopic findings. Hence, interstitial

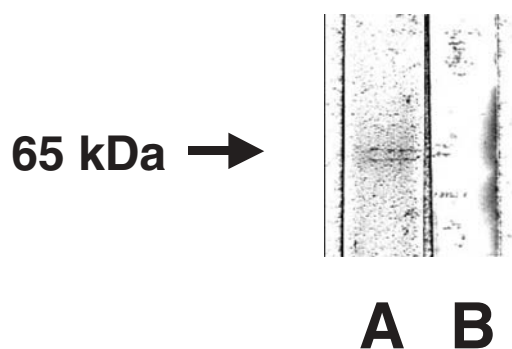

Fig. 5A,B. Western blot showing reactivity to human recombinant type 3 muscarinic acetylcholine receptor (M3R). M3R (2 µg/lane) was subjected to 10% sodium dodecyl sulfate–polyacrylamide gel electrophoresis, transferred onto polyvinylidene difluoride membrane, and probed with the patient's serum or serum of a healthy control (1/100 dilution). After washing, the membrane was incubated with alkaline phosphatase-conjugated anti-human IgG. **A** Autoantibody to M3R was detected as a band at 65 kDa in serum of the patient. **B** No blot reactivity was observed in serum of a healthy control

cystitis may be misdiagnosed as simple bacterial cystitis, thus leading to unnecessary administration of antibiotics, or as neurogenic bladder.

The relationship between Sjögren's syndrome and interstitial cystitis has not been clarified. In both diseases it has been reported that the expression level of HLA-DR in the epithelia is high^{20,21} and that the proportion of CD4⁺ T-helper cells in infiltrating cells is high,^{22,23} suggesting the existence of a common immunological abnormality. Van De Merwe and colleagues proposed the following onset mechanism: autoantibodies blocking muscarinic receptors, which are involved in contraction of smooth muscles, are produced in patients with Sjögren's syndrome, thus resulting in interstitial cystitis.²⁴

We detected autoantibody to M3R in our patient's serum by Western blotting. Recent studies suggest that autoantibody to M3R may cause secretory dysfunction that leads to dry mouth in patients with Sjögren's syndrome.^{10,25,26} Studies have also shown that sera from patients with Sjögren's syndrome inhibit smooth muscle contraction of isolated bladder strips in response to stimulation of M3R by a muscarinic receptor agonist. Autoantibody to M3R may explain manifestations of autonomic dysfunction, such as interstitial cystitis, in some patients with Sjögren's syndrome.

However, Gao and colleagues reported that autoantibodies to M3R were positive in a majority (9 of 11) of Sjögren's syndrome patients tested,²⁷ indicating that interstitial cystitis will not develop in all patients with Sjögren's syndrome who have autoantibodies to M3R. Further studies are needed to clarify the role of anti-M3R antibody in the development of interstitial cystitis in patients with Sjögren's syndrome.

Hydraulic dilatation, oral agents such as steroids, antidepressants, suptatostilate, and pentosan polysulfate, and intravesical injection of dimethyl sulfoxide are available as treatments,^{12,28–33} however, there is no established treatment. In this case, we started treatment with steroids because we suspected autoimmune abnormalities could be involved in this case and because steroids were effective in combination with other therapies in the treatment of interstitial cystitis accompanying Sjögren's syndrome in all three reported cases in Japan (Table 1).

Interstitial cystitis can be easily confused with many different bladder diseases, and some patients with interstitial cystitis cannot get appropriate treatment because of misdiagnosis. To enable early treatment, it is necessary to consider interstitial cystitis when a patient with Sjögren's syndrome complains of urinary symptoms such as urinary frequency, urgency, nocturia, and suprapubic pain.

Table 1. Reported cases of interstitial cystitis with Sjögren's syndrome in Japan

Case	First author ^{Ref.}	Year	Age (years)/sex	Therapy	Outcome
1	Higuchi ¹¹	1998	53/F	Hydraulic dilatation → prednisolone	Improved
2	Nagaoka ¹²	2003	77/F	Prednisolone + suptatostilate	Improved
3	Shibata ¹³	2004	53/F	Prednisolone + cyclosporin	Improved
4	Present study		51/F	Prednisolone + hydraulic dilatation	Improved

References

- Parsons CL. Prostatitis, interstitial cystitis, chronic pelvic pain, and urethral syndrome share a common pathophysiology: lower urinary dysfunction epithelium and potassium recycling. *Urology* 2003;62:976–82.
- Holm-Bentzen M, Jacobsen F, Nerstrom B, Lose G, Kristensen JK, Pedersen RH, et al. Painful bladder disease: clinical and pathoanatomical differences in 115 patients. *J Urol* 1987;138:500–2.
- Johansson SL, Fall M. Clinical features, and spectrum of light microscopic changes in interstitial cystitis. *J Urol* 1990;143:1118–24.
- Theoharides TC, Sant GR. Bladder mast cell activation in interstitial cystitis. *Semin Urol* 1991;9:74–87.
- Anderson JB, Parivar F, Lee G, Wallington TB, MacIver AG, Bradbrook RA, et al. The enigma of interstitial cystitis—an autoimmune disease? *Br J Urol* 1989;63:58–63.
- De La Serna AR, Alarcon-Segovia D. Chronic interstitial cystitis as an initial manifestation of systemic lupus erythematosus. *J Rheumatol* 1981;8:808–10.
- Van De Merwe J, Kamerling R, Arendsen E, Mulder D, Hooijkaas H. Sjögren's syndrome in patients with interstitial cystitis. *J Rheumatol* 1993;20:962–6.
- Alagiri M, Chottiner S, Ratner V, Slade D, Hanno PM. Interstitial cystitis: unexplained associations with other chronic disease and pain syndromes. *Urology* 1997;49:52–7.
- Elbadawi A. Interstitial cystitis: a critique of current concepts with a new proposal for pathologic diagnosis and pathogenesis. *Urology* 1997;49:14–40.
- Waterman S, Gordon TP, Rischmueller M. Inhibitory effects of muscarinic receptor autoantibodies on parasympathetic neurotransmission in Sjögren's syndrome. *Arthritis Rheum* 2000;43:1647–54.
- Higuchi M, Migita T, Yoshizawa S, Horiuchi T, Nakashima H, Niho Y. Interstitial cystitis in case of primary Sjögren's syndrome (in Japanese). *Ryumachi* 1998;38:34–8.
- Nagaoka M, Tamaoki J, Gotoh S, Nakazawa H, Nagai A. A case of Sjögren's syndrome accompanied by interstitial cystitis and interstitial pneumonia improved by Suplatast Tosilate and prednisolone (in Japanese). *Arerugi* 2003;52:450–3.
- Shibata S, Ubara Y, Sawa N, Tagami T, Hosino J, Yokota M, et al. Severe interstitial cystitis associated with Sjögren's syndrome. *Intern Med* 2004;43:248–52.
- Gillenwater JY, Wein AJ. Summary of the national institute of arthritis, diabetes, digestive and kidney diseases workshop on interstitial cystitis, National Institutes of Health, Bethesda, Maryland, August 28–29, 1987. *J Urol* 1988;140:203–6.
- Vitali C, Bombardieri S, Moutsopoulos HM, Balestrieri G, Bencivelli W, Bernstein RM, et al. Preliminary criteria for the classification of Sjögren's syndrome. Results of a prospective concerted action supported by the European community. *Arthritis Rheum* 1993;36:340–7.
- Ito T, Miki M, Yamada T. Interstitial cystitis in Japan. *BJU Int* 2000;86:634–7.
- Curhan GC, Speizer FE, Hunter DJ, Curhan SG, Stampfer MJ. Epidemiology of interstitial cystitis: a population based study. *J Urol* 1999;161:549–52.
- Oravisto KJ. Epidemiology of interstitial cystitis. *Ann Chir Gynaecol Fenn* 1975;64:75–7.
- Bade JJ, Rijcken B, Mensink HJ. Interstitial cystitis in the Netherlands: prevalence, diagnostic criteria and therapeutic preferences. *J Urol* 1995;154:2035–7.
- Liebert M, Wedemeyer G, Stein JA, Washington RW Jr, Van Waes C, Carey TE, et al. Evidence for urothelial cell activation in interstitial cystitis. *J Urol* 1993;149:470–5.
- Kerttula TO, Collin P, Polci A, Korpela M, Partanen J, Maki M. Distinct immunologic features of Finnish Sjögren's syndrome patients with HLA alleles DRB1*0301, DQA1*0501, and DQB1*0201. Alternations in circulating T cell receptor gamma/delta subsets. *Arthritis Rheum* 1996;39:1733–9.
- Christmas TJ. Lymphocyte sub-populations in the bladder wall in normal bladder, bacterial cystitis and interstitial cystitis. *Br J Urol* 1994;73:508–15.
- Spadaro A, Riccieri V, Benfari G, Scillone M, Taccari E. Soluble interleukin-2 receptor in Sjögren's syndrome: relation to main serum immunological and immunohistochemical parameters. *Clin Rheumatol* 2001;20:319–23.
- Van de Merwe JP, Arendsen HJ. Interstitial cystitis: a review of immunological aspects of the aetiology and pathogenesis, with a hypothesis. *BJU Int* 2000;85:995–9.
- Brayer JB, Cha S, Nagashima H, Yasunari U, Lindberg A, Diggs S, et al. IL-4-dependent effector phase in autoimmune exocrinopathy as defined by the NOD. IL-4-gene knockout mouse model of Sjögren's syndrome. *Scand J Immunol* 2001;54:133–40.
- Nguyen KH, Brayer J, Cha S, Diggs S, Yasunari U, Hilal G, et al. Evidence for antimuscarinic acetylcholine receptor antibody-mediated secretory dysfunction in NOD mice. *Arthritis Rheum* 2000;43:2297–306.
- Gao J, Cha S, Jonsson R, Opalko J, Peck AB. Detection of anti-type 3 muscarinic acetylcholine receptor autoantibodies in the sera of Sjögren's syndrome patients by use of a transfected cell line assay. *Arthritis Rheum* 2004;50:2615–21.
- Nickel JC, Forrest J, Barkin J, Payne C, Mosbaugh P. Safety and efficacy of up to 900mg/day polysulfate sodium (elmiron) in patients with Interstitial cystitis. *Urology* 2001;57(6 suppl 1):122–3.
- Hanno PM, Beuhler J, Wein AJ. Use of amitriptyline in the treatment of interstitial cystitis. *J Urol* 1989;141:846–8.
- Perez-Marrero R, Emerson LE, Feltis JT. A controlled study of dimethyl sulfoxide in interstitial cystitis. *J Urol* 1988;140:36–9.
- Emtage J, Morales A, Heaton JPW, Perez-Marrero R. Treatment of interstitial cystitis with intravesical heparin. *Br J Urol* 1994;73:504–7.
- Bristow SE, Hasan ST, Neal DE. TENS: a treatment option for bladder dysfunction. *Int Urogynecol J Pelvic Floor Dysfunct* 1996;7:185–90.
- Ueda T, Tamaki M, Ogawa O, Yamauchi T, Yoshimura N. Improvement of interstitial cystitis symptoms and problems that developed during treatment with oral IPD-1151T *J Urol*. 2000;164:1917–20.